



HAL
open science

Cytoplasmic LXR expression is an independent marker of poor prognosis for patients with early stage primary breast cancer

Wanting Shao, Christina Kuhn, Doris Mayr, Nina Ditsch, Magdalena Kailuwait, Verena Wolf, Nadia Harbeck, Sven Mahner, Udo Jeschke, Vincent Cavallès, et al.

► To cite this version:

Wanting Shao, Christina Kuhn, Doris Mayr, Nina Ditsch, Magdalena Kailuwait, et al.. Cytoplasmic LXR expression is an independent marker of poor prognosis for patients with early stage primary breast cancer. *Journal of Cancer Research and Clinical Oncology*, 2021, 147 (9), pp.2535-2544. 10.1007/s00432-021-03670-y . hal-03358570

HAL Id: hal-03358570

<https://hal.science/hal-03358570>

Submitted on 29 Sep 2021

HAL is a multi-disciplinary open access archive for the deposit and dissemination of scientific research documents, whether they are published or not. The documents may come from teaching and research institutions in France or abroad, or from public or private research centers.

L'archive ouverte pluridisciplinaire **HAL**, est destinée au dépôt et à la diffusion de documents scientifiques de niveau recherche, publiés ou non, émanant des établissements d'enseignement et de recherche français ou étrangers, des laboratoires publics ou privés.



Distributed under a Creative Commons Attribution 4.0 International License



Cytoplasmic LXR expression is an independent marker of poor prognosis for patients with early stage primary breast cancer

Wanting Shao^{1,2} · Christina Kuhn³ · Doris Mayr⁴ · Nina Ditsch³ · Magdalena Kailuwait¹ · Verena Wolf¹ · Nadia Harbeck¹ · Sven Mahner¹ · Udo Jeschke^{1,3}   · Vincent Cavailles⁵ · Sophie Sixou^{1,6,7}

Received: 23 March 2021 / Accepted: 20 May 2021 / Published online: 3 June 2021
© The Author(s) 2021, corrected publication 2021

Abstract

Purpose The aim of this study was to investigate the expression of liver X receptors α/β (LXR) in primary breast cancer (BC) tissues and to analyze its correlations with clinicopathological parameters including patient survival.

Methods In a well-characterized cohort of 305 primary BC, subcellular distribution of LXR was evaluated by immunohistochemistry. Correlations with clinicopathological characteristics as well as with patient outcome were analyzed.

Results LXR was frequently localized in both nuclei and cytoplasm of BC cells, with stronger staining in nuclei. Total and nuclear LXR expression was positively correlated with ER and PR status. Overall survival analysis demonstrated that cytoplasmic LXR was significantly correlated with poor survival and appeared as an independent marker of poor prognosis, in stage I but not in stage II–III tumors

Conclusion Altogether, these data suggest that cytoplasmic LXR could be defined as a prognostic marker in early stage primary BC.

Keywords Breast cancer · Early stage · Prognostic marker · LXR · Subcellular location

✉ Udo Jeschke
udo.jeschke@med.uni-muenchen.de;
Udo.Jeschke@uk-augsburg.de

Wanting Shao
schaowt111@126.com

Christina Kuhn
Christina.kuhn@uk-augsburg.de

Doris Mayr
doris.mayr@med.uni-muenchen.de

Nina Ditsch
nina.ditsch@uk-augsburg.de

Magdalena Kailuwait
magdalena.kailuweit@swmbrk.de

Verena Wolf
verena-wolf@gmx.net

Nadia Harbeck
nadia.harbeck@med.uni-muenchen.de

Sven Mahner
sven.mahner@med.uni-muenchen.de

Vincent Cavailles
vincent.cavaillès@inserm.fr

Sophie Sixou
sophie.sixou@inserm.fr

- 1 Department of Obstetrics and Gynecology, Breast Center, LMU University Hospital, Munich, Germany
- 2 Department of Breast Center, School of Medicine, The First Affiliated Hospital, Zhejiang University, Hangzhou 310003, China
- 3 Department of Gynecology and Obstetrics, University Hospital Augsburg, Stenglinstr. 2, 86156 Augsburg, Germany
- 4 Department of Pathology, LMU Munich, Munich, Germany
- 5 IRCM—Institut de Recherche en Cancérologie de Montpellier, INSERM U1194, Université Montpellier, Parc Euromédecine, 208 rue des Apothicaires, F-34298 Montpellier, France
- 6 Faculté Des Sciences Pharmaceutiques, Université Toulouse III - Paul Sabatier, 31062 Toulouse, France
- 7 Cholesterol Metabolism and Therapeutic Innovations, Cancer Research Center of Toulouse (CRCT), UMR 1037, INSERM, UPS, Université de Toulouse, CNRS, 31037 Toulouse, France

Abbreviations

| | |
|-----------|--|
| ABCA1 | ATP-binding cassette transporter A1 |
| BC | Breast cancer |
| CI | Confidence interval |
| DCIS | Ductal carcinoma in situ |
| ER | Estrogen receptor |
| FISH | Fluorescence in situ hybridization |
| HER2 | Human epidermal growth factor receptor 2 |
| HR | Hazard ratio |
| IHC | Immunohistochemistry |
| IRS | Immunoreactive score |
| LMU | Ludwig-Maximilians-University |
| LXR | Liver X receptor |
| cM | Metastasis |
| NR | Nuclear receptor |
| NST | Non-special type |
| OS | Overall survival |
| PBS | Non-special type |
| pN | Lymph-node status |
| PPAR | Peroxisome proliferator-activated receptor |
| PR | Progesterone receptor |
| pT | Tumor size |
| ROC-curve | Receiver-operating characteristic curve |
| RXR | Retinoid X receptor |
| THR | Thyroid hormone receptor |

Introduction

Breast cancer (BC) has surpassed lung cancer as the most frequent diagnosed cancer worldwide in 2020 and is still the leading cause of cancer death among women (Sung et al. 2021). Therapeutic strategies for BC are defined according to the immunohistochemical detection of tumor biomarkers which include estrogen receptor (ER), progesterone receptor (PR), epidermal growth factor receptor 2 (HER2), and Ki67 (Harbeck et al. 2019). Systemic therapy approaches, including endocrine therapy, anti-HER2 therapy, and chemotherapy, have achieved success in improving clinical outcomes of early BC patients (Harbeck and Gnant 2017; Pondé et al. 2019).

However, many early stage patients suffer long-term relapse or metastasis after routine treatments. Therefore, identification of novel biomarkers is necessary for advances in individualized and/or combined BC therapies. Among the early stage primary BC which is expected to have a good prognosis according to the above-mentioned markers, a special need exists for new markers to identify the subgroup of patients that will eventually relapse from their disease.

Beside ER and PR, other nuclear receptors (NR) play a role in BC, as we and other have reported earlier (Bock et al. 2014; Ditsch et al. 2012; Doan et al. 2017; Heublein et al. 2017; Jalaguier et al. 2017; Jeschke et al. 2019; Shao

et al. 2020a, 2020b; Zhang et al. 2017). Liver X receptors (LXRs) belong to the NR superfamily (Wang and Tontonoz 2018) and have two isotypes, LXR α and LXR β (encoded by the *NR1H3* and *NR1H2* gene, respectively). LXR α is highly expressed in adipose tissue, liver, adrenal glands, lungs, and gastrointestinal tract, while LXR β is widely expressed (Repa and Mangelsdorf 2000). Upon activation by ligands, LXRs heterodimerize with retinoid X receptors (RXRs) and bind to target gene promoters, resulting in the regulation of various cellular parameters such as cholesterol synthesis and transport, glucose homeostasis, inflammatory, and immune responses (Bilotta et al. 2020; Lin and Gustafsson 2015).

LXR are also important actors in cancer biology. Indeed, previous studies revealed that natural LXR ligands (namely 25- and 27-hydroxycholesterol) play an important role in lung and breast cancer by promoting invasion, migration, and metastasis through an LXR-dependent pathway (Chen et al. 2017; Nazih and Bard 2020; Nelson et al. 2013). Nonetheless, studies based on LXR activation using the synthetic agonists T0901317 and/or GW3965 reported antineoplastic effects in various cancer types (Derangère et al. 2014; Lou et al. 2019; Pommier et al. 2010; Scoles et al. 2010; Vedin et al. 2009; Wang et al. 2019; Zhong et al. 2020). In various LXR-positive human BC cell lines, LXR agonists inhibited cell proliferation and increased p53 protein level (Vedin et al. 2009).

Moreover, LXR expression was reduced in liver and prostate cancers as compared to the adjacent normal tissues, indicating that LXR expression decreases during carcinogenesis (Chen et al. 2020; Long et al. 2018). However, little is known about LXR expression and its prognostic value in breast cancer.

In the present study, we analyzed LXR α/β expression by immunohistochemistry (IHC) in a well-characterized cohort of 305 primary BC patients. We quantified LXR levels both in the nuclear and cytoplasmic compartments, and analyzed correlations with clinicopathological parameters and patient survival.

Materials and methods

Patient cohort

All samples ($n = 305$, two cases from one patient with bilateral BC) in this retrospective analysis were collected at the Department of Obstetrics and Gynecology of the Ludwig-Maximilians-University Munich, Germany between 2000 and 2002. This study was approved by the Ethical Committee of the Medical Faculty, Ludwig-Maximilian-University, Munich, Germany (approval number 048-08; 18th of March 2008) and informed consent was obtained from all patients. Patient data obtained from the Munich Cancer Registry were

pseudonymized and samples were encoded during experiments and statistical analysis. All clinical diagnostic and therapeutic procedures were completed before this study. All tumors were evaluated according to UICC TNM classification, including tumor size (pT), lymph-node involvement (pN), and distant metastasis (cM). Tumor grade was confirmed by an experienced pathologist (Dr. D. Mayr) of the LMU Department of Pathology, according to a modification of Elston and Ellis grading proposed by Bloom and Richardson. ER, PR, HER2, and Ki67 were determined by an experienced pathologist (LMU Department of Pathology) at first diagnosis using immunohistochemistry. For ER and PR staining, tissues showing nuclear staining in more than 10% of tumor cells were considered as hormone receptor-positive. HER2 expression was analyzed with an automated staining system (Ventana; Roche, Mannheim, Germany), according to the manufacturer's instructions. Cases were regarded as negative for 0 or 1+ score, and positive for 3+ scores. All cases with 2+ scores needed a further evaluation, i.e., fluorescence in situ hybridization (FISH) testing. Ki67 cut-off used to differentiate luminal A from luminal B tumors (all HER2-negative) was 14% as commonly used at the time of diagnosis.

Immunohistochemistry (IHC)

Immunohistochemical staining for LXR was performed as previously described (Jeschke et al. 2019; Müller et al. 2019; Shao et al. 2020a, 2020b; Sixou et al. 2018). Briefly, whole tissue sections were cut and prepared from paraffin-embedded BC samples using standard protocols. After deparaffinizing in xylol for 20 min, endogenous peroxidase reaction was blocked with 3% hydrogen peroxide in methanol. Next, slides were rehydrated with a series of descending alcohol dilution and then boiled in a pressure cooker for 5 min, and immersed in sodium citrate buffer. Phosphate-buffered saline (PBS) was used for all washes and sections were incubated in blocking solution (ZytoChem Plus HRP Polymer System Kit, ZYTOMED Systems GmbH, Berlin, Germany) before incubation with primary antibody against LXR (LS-B262, Lifespan Biosciences, WA, USA) with a 1:200 dilution for 16 h at 4 °C. The antibody used was raised against A synthetic peptide made to an internal portion of the human LXR protein sequence (between residues 50–150), resulting in specificity against both LXR α and LXR β isoforms. After incubation with a biotinylated secondary anti-rabbit IgG antibody, and with the associated avidin–biotin–peroxidase complex (both Vectastain Elite ABC Kit; Vector Laboratories, Burlingame, CA, USA), visualization was performed with substrate and chromogen 3, 3'-diaminobenzidine (DAB; Dako, Glostrup, Denmark). Negative and positive controls were used to assess the specificity of the immunoreactions. Negative controls (colored in blue) were

performed in BC tissue by replacement of the primary antibodies by species-specific (rabbit/mouse) isotype control antibodies (Dako, Glostrup, Denmark). Appropriate positive controls (placenta samples) were included in each experiment. Sections were counterstained with acidic hematoxylin, dehydrated and immediately mounted with Eukitt (Merck, Darmstadt, Germany) before manual analysis with a Diaplan light microscope (Leitz, Wetzlar, Germany) with 25 \times magnification. Pictures were obtained with a digital CCD camera system (JVC, Tokyo, Japan).

The staining of LXR was assessed according to a semi-quantitative immunoreactive score (IRS), determined by multiplication of the positive cell proportion score (0=0%, 1=1–10%, 2=11–50%, 3=51–80%, and 4=81–100% stained cells) and the staining intensity score (0=negative, 1=weak, 2=moderate, and 3=strong). As previously described for RIP140, PPAR γ , and THR β 1 (Shao et al. 2020a, 2020b), LXR cytoplasmic and nuclear staining results were evaluated in parallel, with a separate determination of cytoplasmic IRS and nuclear IRS. Total IRS was calculated by the sum of cytoplasmic and nuclear IRS. For all other markers, staining and IRS were determined in the whole cells, without differentiation of nuclear and cytoplasmic staining. A total of hundred cells (three spots with around 30 cells each) were analyzed for each sample and the IRS corresponded to the mean of the IRS determined on the three spots by two independent blinded observers. Discordant cases were re-evaluated by both observers together. After re-evaluation, both observers agreed on the result.

Statistical and survival analysis

Receiver-operating characteristic (ROC) curve analyses were performed to calculate the optimal cut-off values between low and high LXR expression, based on the maximum differences of sensitivity and specificity. The threshold determined regarding OS was an IRS > 2.5 for nuclear LXR, > 5 for cytoplasmic LXR and > 8.5 for total LXR, which were used to determine the percentages of tumors expressing low or high LXR levels described in Table 2. Correlation analyses presented in Tables 3 and 4 were performed by calculating the Spearman's-Rho correlation coefficient (p values of Spearman's-Rho test presented).

Survival times were compared by Kaplan–Meier graphics and OS differences were tested for significance using the chi-square statistics of the log-rank test. Data were assumed to be statistically significant in the case of p value < 0.05. Kaplan–Meier curves and estimates were then provided for each group and each marker. The p value and the number of patients analyzed in each group are given for each chart.

Statistical analyses above were performed using SPSS 25 (IBMSPSS Statistics, IBM Corp., Armonk, NY, USA).

For all analyses, *p* values below 0.05 (*), 0.01 (**), or 0.001 (***) were considered statistically significant.

Results

Expression of LXR in primary BC tissues

LXR expression was assessed by IHC in a cohort of 305 primary BC samples (with clinical characteristics summarized in Table 1). We used an antibody directed to both LXR α and LXR β isoforms, to focus on the importance of the subcellular expression of both isoforms. Among these samples, one bilateral primary BC was regarded as two individual cases. During follow-up, 40 patients have experienced a local recurrence, 58 have developed distant metastases, and 88 have died. Median age at initial diagnosis was 57.8 ± 0.7 years (range 26.7–94.6 years) and median follow-up time was 125 ± 38.6 months (range 1–153 months).

LXR immunoreactivity was present in both nucleus and cytoplasm of cancer cells. Examples of LXR staining from 5 patients are displayed in Fig. 1, with nucleo:cytoplasmic immunoreactive score (IRS) ratio indicated in each panel. Extreme (0:0 or 12:8) and intermediate (6:6) IRS were shown in panels A–C all showing equivalent distribution of LXR staining in the nuclear and cytoplasmic compartments. Besides, tumors with low nuclear and high cytoplasmic LXR expression (0:6) or with high nuclear and low cytoplasmic IRS (12:0) were also observed and are exemplified in panels D and E, respectively.

Distribution and correlation of LXR expression were analyzed in the whole cohort (Table 2). The mean IRS values of nuclear and cytoplasmic LXR expression were 5.11 and 3.05, respectively, demonstrating that LXR expression was stronger in the nucleus than in the cytoplasm. Both nuclear and cytoplasmic LXR expression was detected in a majority of BC samples, since only 15.41% and 28.52% of the tumors expressed no detectable nuclear and cytoplasmic LXR, respectively (Table 2).

Based on IRS cut-offs defined by performing an ROC-curve analysis for OS, all patients were divided into low and high expression subgroups. Based on these nuclear and cytoplasmic LXR cut-off values, an inverse distribution of BC was noticed, with a majority of samples exhibiting a high nuclear IRS (73.77% of the tumors) and a low cytoplasmic one (77.70%). Total LXR was positively correlated with nuclear and cytoplasmic ($p = 4.23 \times 10^{-75}$ and 1.84×10^{-38} , respectively), and a positive correlation ($p = 0.012$) was also detected between nuclear and cytoplasmic LXR expression.

Table 1 Clinical and pathological characteristics of all patients

| Clinical and pathological characteristics ^a | <i>n</i> = 305 ^b | % |
|--|-----------------------------|-------|
| Age , median (years) | 57.88 | |
| Follow-up , average (months) | 110.22 | |
| Median | 125 | |
| Histology^c | | |
| Invasive lobular | 40 | 13.11 |
| Invasive medullar | 10 | 3.28 |
| Invasive mucinous | 4 | 1.31 |
| No special type (NST) | 160 | 52.46 |
| DCIS with NST | 79 | 25.90 |
| Unknown | 12 | 3.93 |
| Focality | | |
| Unifocal | 167 | 54.75 |
| Multifocal and/or multicentric | 138 | 45.25 |
| ER status | | |
| Positive | 246 | 80.66 |
| Negative | 59 | 19.34 |
| PR status | | |
| Positive | 179 | 58.69 |
| Negative | 126 | 41.31 |
| HER2 status | | |
| Positive | 35 | 11.48 |
| Negative | 268 | 87.87 |
| Unknown | 2 | 0.66 |
| Molecular subtype (IHC) | | |
| Luminal A (Ki67 \leq 14%) | 169 | 55.41 |
| Luminal B (Ki67 > 14%) | 61 | 20.00 |
| HER2 positive | 26 | 8.52 |
| HER2 non-luminal | 8 | 2.62 |
| Triple negative | 39 | 12.79 |
| Unknown | 2 | 0.66 |
| Grade | | |
| I | 15 | 4.92 |
| II | 102 | 33.44 |
| III | 45 | 14.75 |
| Unknown | 143 | 46.89 |
| Staging | | |
| Stage I | 135 | 44.26 |
| Stage II | 138 | 45.24 |
| Stage III | 16 | 5.25 |
| Unknown | 16 | 5.25 |
| Tumor size | | |
| pT1 | 192 | 65.31 |
| pT2 | 86 | 29.25 |
| pT3 | 4 | 1.36 |
| pT4 | 12 | 4.08 |
| Unknown | 11 | 3.61 |
| Lymph-node metastasis | | |
| Yes | 125 | 40.98 |
| No | 164 | 53.77 |
| Unknown | 16 | 5.25 |

Table 1 (continued)

| Clinical and pathological characteristics ^a | <i>n</i> = 305 ^b | % |
|--|-----------------------------|-------|
| Local recurrence | | |
| Yes | 40 | 13.11 |
| No | 254 | 83.28 |
| Unknown | 11 | 3.61 |
| Distant metastases | | |
| Yes | 58 | 19.02 |
| No | 236 | 77.38 |
| Unknown | 11 | 3.61 |

^aAll information given refers to the primary tumor

^bOne of 304 patients are bilateral primary BC, so we deal with the tumor as individual one (*n* = 305)

^cNST include the formerly called “Invasive ductal” and “other” types; DCIS is for Ductal carcinoma in situ

Correlation between LXR expression and clinical parameters

Using Spearman’s-Rho test, we analyzed the correlation between LXR expression and known clinicopathological features, including age, tumor size (pT), lymph-node status

(pN), metastasis (cM), histology, stage, tumor grade, ER, PR, and HER2 status. As shown in Table 3, total and nuclear LXR expression were positively correlated with ER and PR status, whereas they were not correlated with other aggressive markers (pT, pN, cM, histology, stage, grade, and HER2 status). It should be noted that at the time of diagnosis, grading was not available for 143 noninvasive lobular carcinoma (classified in the NST group in Table 1). No significant associations were observed between cytoplasmic LXR and all parameters mentioned in Table 3.

Correlation between cytoplasmic LXR expression and patient OS

As described in Table 2, we optimized the IRS cut-off values of LXR by performing ROC-curve analysis and divided the patient cohort into low and high expressing subgroups for all survival analyses. Comparisons of patient OS according to LXR expression levels were subsequently calculated by Kaplan–Meier analyses. Considering the whole cohort, no statistically significant correlations of nuclear, cytoplasmic, or total LXR expression were found with patient outcome (Fig. 2). Nonetheless, the trend existed with a possible

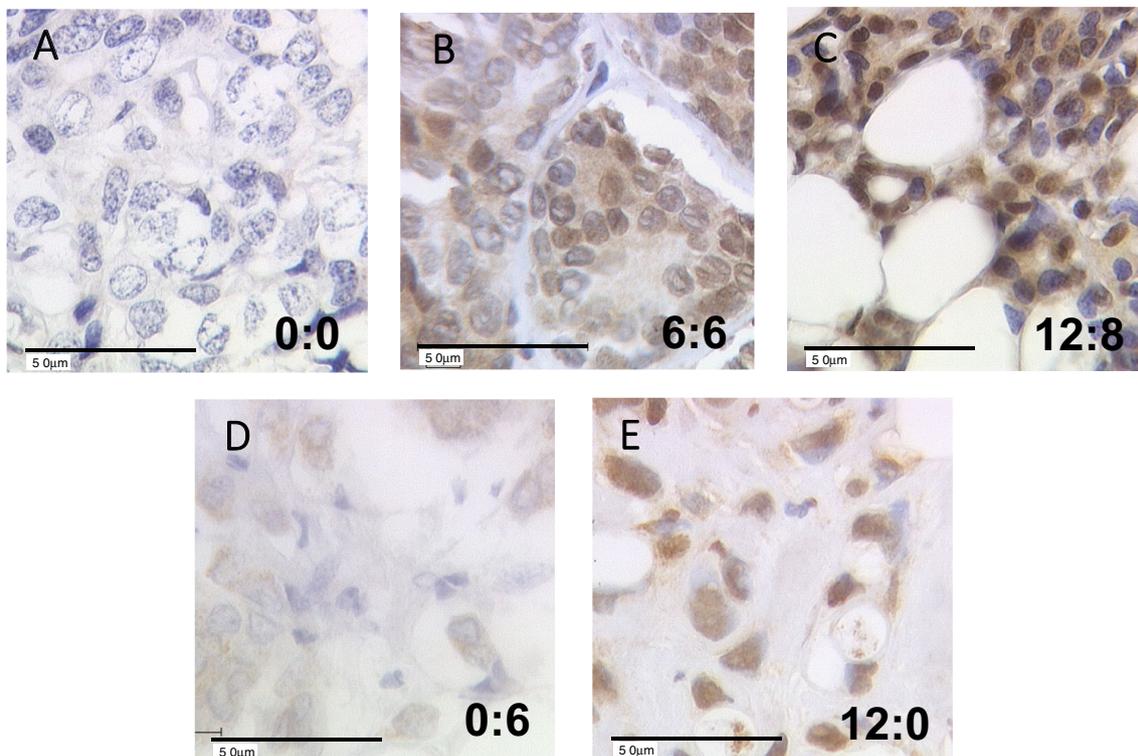

Fig. 1 Immunohistochemical staining of LXR in BC samples. LXR staining is illustrated for five patients with absent, intermediate, or high LXR expression. Examples of tumors with opposite nucleo-cytoplasmic expression of LXR are given in panels **D** and **E**.

Nucleo:cytoplasmic IRS (immunoreactive score) ratios are indicated in each photomicrograph ($\times 25$ magnification) and scale bar equals 50 μ m

Table 2 Distribution and correlation of LXR expression

| | Total | Nuclear | Cytoplasmic |
|-------------------------|-----------------|------------------|-----------------|
| Mean IRS \pm SE | 8.16 \pm 0.27 | 5.11* \pm 0.20 | 3.05 \pm 0.15 |
| IRS range | 0–20 | 0–12 | 0–12 |
| IRS cut-off | 8.5 | 2.5 | 5 |
| Negative expression | 32 (10.49%) | 47 (15.41%) | 87 (28.52%) |
| Low expression | 161 (52.79%) | 80 (26.23%) | 237 (77.70%) |
| High expression | 144 (47.21%) | 225 (73.77%) | 68 (22.30%) |
| Correlation coefficient | | | |
| Nuclear LXR | 0.819*** | 1.000 | 0.144* |
| Cytoplasmic LXR | 0.653*** | 0.144* | 1.000 |

IRS cut-offs for low and high expression (defined using ROC-curve analysis) were defined by performing an ROC-curve analysis for OS. Correlations were statistically significant for $p < 0.05$ (*) or $p < 0.001$ (***) using Spearman-Rho test using mean bilateral analysis

Table 3 Correlation between LXR expression and clinicopathological markers

| | Total | Nuclear | Cytoplasmic |
|-----------|--------|----------|-------------|
| Age | -0.077 | -0.050 | -0.057 |
| pT | -0.049 | -0.027 | -0.032 |
| pN | -0.089 | -0.088 | -0.025 |
| cM | -0.025 | -0.014 | -0.040 |
| Histology | 0.015 | 0.043 | -0.042 |
| Stage | -0.055 | -0.006 | -0.059 |
| Grade | -0.146 | -0.154 | -0.036 |
| ER | 0.137* | 0.172*** | 0.006 |
| PR | 0.116* | 0.114* | 0.037 |
| HER2 | 0.016 | -0.040 | 0.083 |

Correlations are statistically significant for $p < 0.05$ (*) or $p < 0.01$ (**), using Spearman-Rho test

favorable survival for the patients with low cytoplasmic LXR expression ($p = 0.068$).

We then stratified patients in two subgroups, according to staging (stage I vs stage II–III). As shown in Fig. 3B, no significant difference was observed in the subgroups of patients with stage II–III ($p = 0.977$), whereas in stage I subgroup (Fig. 3A), patients with tumors showing a low level of cytoplasmic LXR expression had a significantly better outcome compared to those with a high level of cytoplasmic LXR ($p = 0.001$).

To better decipher this correlation with survival, we also stratify patients according to lymph-node status (negative vs positive) and tumor size (pT1 vs pT2–3). The correlation of cytoplasmic LXR with patient OS was significant in lymph-node negative tumors (Fig. 3C $p = 0.040$) but not in the subgroup of patients with tumors presenting lymph-node invasion ($p = 0.359$). The correlation was even more significant in the subgroup of patient with pT1 tumors ($p = 0.00032$, Fig. 3E) and lost in the pT2–3 subgroup ($p = 0.198$, Fig. 3F).

As a control, we also analyzed OS according to the expression of RXR, the heterodimerization partner of LXR. No significant correlations with OS were found in the whole cohort or in the subgroups according to staging, lymph-node status, or tumor size (Supplementary Fig. 1). Altogether, these data demonstrated that cytoplasmic LXR expression is associated with poor prognosis in patients with early stage BC (i.e., with small and noninvasive tumors).

Cytoplasmic LXR expression as an independent prognostic parameter

Multivariate analyses were performed for the whole cohort and for the two subgroups according to staging (stage I vs stage II–III), using a Cox regression model with cytoplasmic LXR expression and other relevant clinicopathological characteristics, namely age at diagnosis, metastasis status, ER, and HER2 (Table 4). All parameters were demonstrated

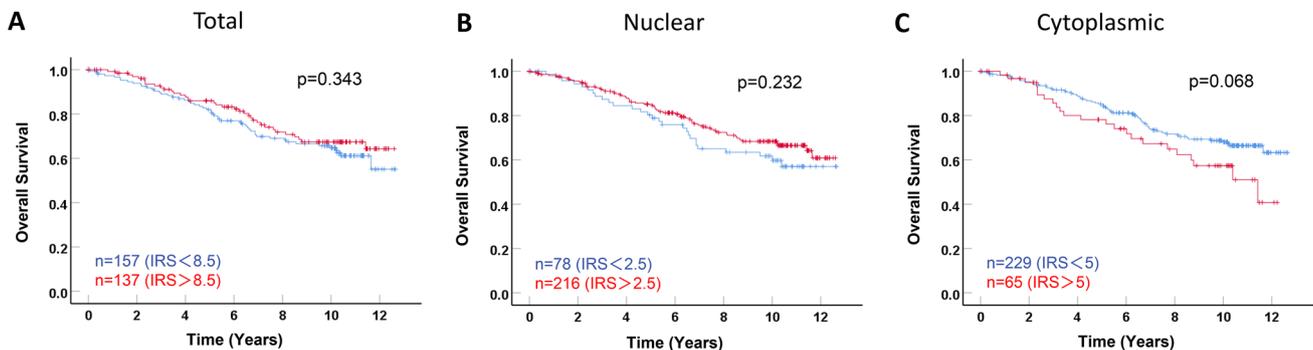

Fig. 2 Kaplan–Meier analyses of patient overall survival (OS) in the whole cohort according to nuclear, cytoplasmic, and total LXR expression. OS Kaplan–Meier curves are presented according to total (A), nuclear (B), and cytoplasmic (C) LXR expression. The optimal

IRS cut-off values for nuclear, cytoplasmic, and total LXR expression were determined as 2.5, 5, and 8.5, respectively. The number of cases for each group is indicated in each panel

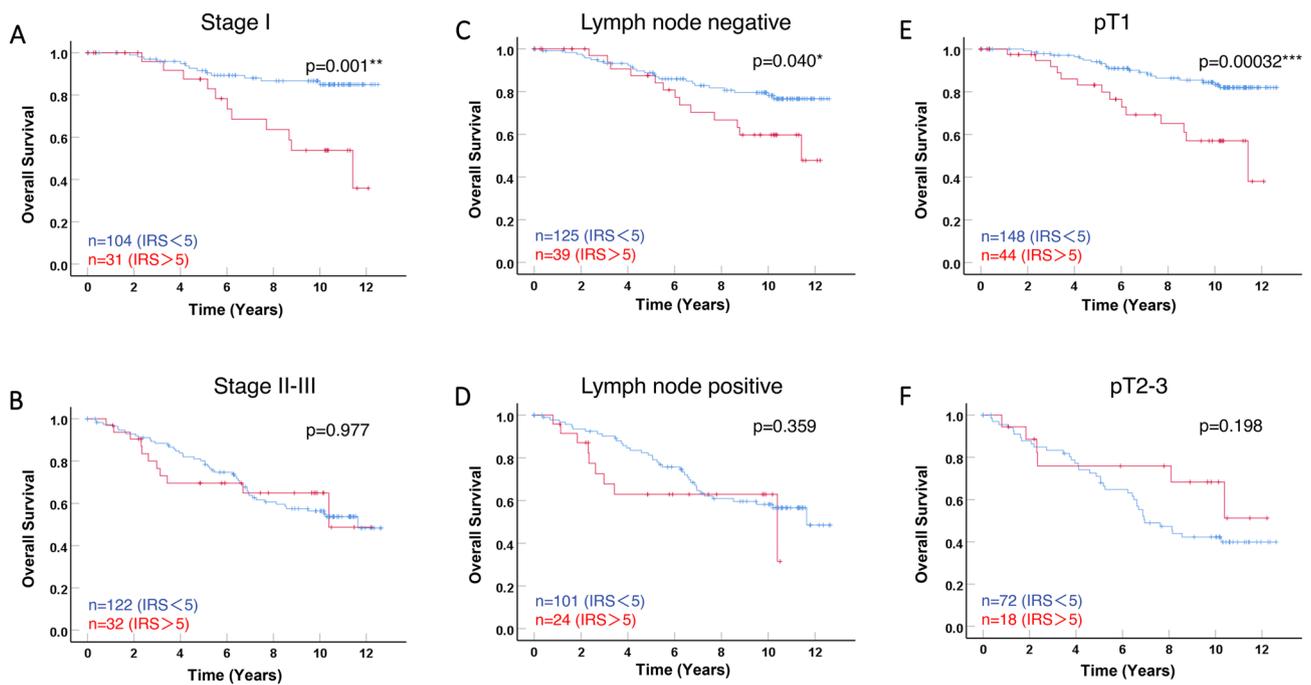

Fig. 3 Kaplan–Meier analyses of patient overall survival for cytoplasmic LXR expression in subgroups according to tumor size, lymph-node status, and staging. Overall survival (OS) curves are presented according to cytoplasmic LXR, for Stage I (A) and stage II–III (B) subgroups of patients, for either lymph-node negative (C) or positive

(D) subgroups, and for the pT1 (E) and pT2–3 (F). The optimal IRS cut-off value of 5 was used and the number of cases for each group is indicated in each panel. Statistical significance is shown as *p* value from log-rank test (**p* < 0.05; ****p* < 0.001)

Table 4 Multivariate analysis of significant clinicopathological variables and of cytoplasmic LXR regarding OS in the whole cohort and in various subgroups

| | Whole cohort (<i>n</i> = 279) | | | Stage I (<i>n</i> = 121) | | | Stage II–III (<i>n</i> = 145) | | |
|-----------------|--------------------------------|-------------|------------------------------|---------------------------|--------------|-----------------------------|--------------------------------|-------------|-----------------------------|
| | HR | 95% CI | <i>p</i> | HR | 95% CI | <i>p</i> | HR | 95% CI | <i>p</i> |
| Age | 1.055 | 1.037–1.074 | 2.95 × 10 ⁻⁹ *** | 1.067 | 1.026–1.109 | 0.001** | 1.049 | 1.028–1.071 | 5 × 10 ⁶ *** |
| cM | 5.692 | 3.666–8.836 | 9.27 × 10 ⁻¹⁵ *** | 18.632 | 6.197–56.014 | 1.91 × 10 ⁻⁷ *** | 4.801 | 2.789–8.264 | 1.50 × 10 ⁻⁸ *** |
| ER | 0.492 | 0.307–0.789 | 0.003** | 0.248 | 0.093–0.659 | 0.005** | 0.513 | 0.290–0.909 | 0.022* |
| HER2 | 1.824 | 1.033–3.220 | 0.038* | 0.758 | 0.203–2.835 | 0.681 | 4.257 | 2.122–8.540 | 4.5 × 10 ⁻⁵ *** |
| Cytoplasmic LXR | 1.871 | 1.156–3.030 | 0.011* | 7.172 | 2.764–18.611 | 5.1 × 10 ⁻⁵ *** | 0.918 | 0.462–1.826 | 0.808 |

HR hazard ratio, CI confidence interval, *p* *p* value

Correlations are statistically significant for *p* < 0.05 (*) or *p* < 0.01 (**), *p* < 0.001 (***)

to be independent prognostic markers of OS for the whole cohort.

Interestingly, cytoplasmic LXR was regarded as an independent prognostic marker in the whole cohort, but this correlation was much stronger in the stage I subgroup, with hazard ratio of 1.871 (95% CI 1.156–3.030; *p* = 0.011) and 7.172 (95% CI 2.764–18.611; *p* = 5.1 × 10⁻⁵), respectively. In contrast, cytoplasmic LXR did not exhibit an independent prognostic value in the stage II–III subgroup. Similarly, cytoplasmic LXR was a strong independent prognostic marker in the pT1 subgroup (data not shown), but not in the

pT2–3 subgroup, nor in the lymph-node negative or positive subgroups.

Discussion

Based on IHC staining analysis, the present study provides evidence for a differential subcellular distribution of LXR expression in primary BC, and is the first evaluation of its correlations with clinicopathological characteristics and patient survival.

We found that LXR was predominantly expressed in the nuclei of BC cells, but was also detected in their cytoplasm. LXR α expression was previously shown to be predominant in nuclei of hepatocellular carcinoma (Long et al. 2018), as LXR β isoform in BC tissues (Le Cornet et al. 2020). Consistent with our results, a previous study reported that LXR β immunoreactivity, not LXR α , was detected both in nuclei and cytoplasm in pancreatic cancer samples, whereas only nuclear staining was present in normal pancreatic ductal epithelial tissues (Candelaria et al. 2014). Besides, LXR β expression was predominantly localized in cytoplasm of gastric cancer cells (Wang et al. 2019) and of colon cancer cells but in nucleus of normal mucosa cells (Courtaut et al. 2015). In a recent study, only nuclear LXR β , and not LXR α , was shown to be expressed in the nuclei of 96 triple-negative BC (Pan et al. 2019). In a study focused on LXR intracellular distribution, unliganded LXR α was retained in nucleus whereas unliganded LXR β was exported to cytoplasm (Prüfer and Boudreaux 2007). In addition, the quick non-genomic activity of LXR β after activation by ligand induced pyroptosis in cytoplasm of colon cancer cells and then LXR β translocated into nucleus to initiate transcriptional activity (Derangère et al. 2014). Activation by T0901317, LXR β translocated into nuclei and inhibited cell proliferation via the Wnt signaling pathway (Wang et al. 2019). Thus, nuclear export of LXR may exist in malignant cells, and intracellular localization of LXR may play different roles in carcinogenesis.

The link between subcellular localization of NR and BC progression seems important parameters in BC etiology. We have previously demonstrated that cytoplasmic PPAR γ is predominantly detected in BC tissues and that it is correlated with poor outcome (Shao et al. 2020a). Besides, nuclear THR β 1 in BC tissue appeared to be a marker for poor prognosis, whereas its cytoplasmic form was correlated with favorable survival (Shao et al. 2020b). Transcriptional activity of NRs is mediated by their subcellular localization through a nuclear localization sequence or export sequence. The specific mechanisms and molecular consequences of the cytoplasmic location of various NRs still have to be investigated.

Correlation analysis between LXR expression and clinicopathological parameters indicated that nuclear and total LXR were positively related to ER and PR. A recent study indicated that ER-negative BC had a high transcription response to LXR agonists compared to ER-positive BC (Hutchinson et al. 2019). Besides, 27-hydroxycholesterol acted as not only an LXR ligand but also as an ER agonist. LXR action was accentuated by inhibition of ER signaling (McDonnell et al. 2014). Induction of *Est*, a transcriptional target gene of LXR, decreased estrogen level in mouse model, leading to suppression of BC progression (Gong et al. 2007). LXR α , LXR β , and their corepressors have

been shown to be differentially expressed in ER-positive vs ER-negative BC tumors (Nazih and Bard 2020). Taken together, further study of crosstalk with ER signaling pathway is needed for LXR molecular mechanism in BC biology.

The present study is the first analysis of LXR expression and survival in BC, although correlations between LXR expression and patient outcome have already been analyzed in other cancers. Indeed, in stage II and III non-small-cell lung cancer patients, high LXR α expression was correlated with a favorable outcome, regardless of its subcellular localization (Melloni et al. 2018). Considering the staining of nuclear with/without cytoplasmic forms in human colon cancer, positive LXR was associated with favorable OS (Yun et al. 2017). Moreover, hepatocellular cancer patients with high nuclear LXR α expression had long-term OS (Long et al. 2018). However, BC patients with higher level of LXR ligand target genes expression had an unfavorable outcome compared to those with lower levels (Nguyen-Vu et al. 2013). It is noteworthy that, in our study, cytoplasmic LXR was an independent prognostic factor for poor OS in the whole cohort, although no statistical significance was observed in Kaplan–Meier analysis.

Interestingly, cytoplasmic LXR was strongly correlated with poor OS in the stage I, pT1, and lymph-node negative subgroups. This correlation was confirmed by multivariate analysis in the stage I (and pT1) subgroup, which appeared stronger than that observed in the whole cohort. Therefore, subcellular distribution of LXR expression appears as a parameter that needs to be taken into account in further studies of its mechanism or prognostic value in malignant tumors. Especially for luminal (ER/PR-positive and HER2-negative) early stage BC, the main concern is to identify patients who need to receive also chemotherapy in addition to endocrine therapy (Harbeck et al. 2019). Next to more complex and expensive genomic signatures, IHC assays that enable identification of the subcellular location of relevant therapeutic markers may also be valuable. Cytoplasmic LXR as a strong and independent prognostic marker in the pT1 subgroup may be an excellent candidate to explore.

Conclusion

In our primary BC cohort, LXR expression, although mostly localized in nuclei, was also detected in the cytoplasm. Cytoplasmic LXR correlated with poor OS in stage I, pT1, and lymph-node negative subgroups. Most importantly, cytoplasmic LXR had a strong and independent prognostic value regarding poor outcome only in early stage primary BC.

Supplementary Information The online version contains supplementary material available at <https://doi.org/10.1007/s00432-021-03670-y>.

Author contributions SS, VC, and UJ conceived and supervised the project. DM, NH, and SM provided the samples and the clinical data. MK and VW performed the IHC staining with the help of CK and under supervision of UJ. WS performed most analysis and wrote the first draft of the complete paper. SS, VC, UJ, and NH contributed to manuscript writing and editing. All authors read and approved the final manuscript.

Funding Open Access funding enabled and organized by Projekt DEAL. SS salary was supported by the University Toulouse 3—Paul Sabatier in Toulouse (France). WS was supported by the China Scholarship Council (CSC) with a 3-year stipend (No. 201606170096) at the University of Munich. The project was supported by the “Centre de Coopération Universitaire Franco-Bavarois” (CCUFB) or “Bayerisch-Französisches Hochschulzentrum” (BFHZ), Project funding FK19-15.

Declarations

Conflict of interest The authors declare that they have no conflict of interest.

Ethics approval and consent This study was approved by the Ethical Committee of the Medical Faculty, Ludwig-Maximilian-University, Munich, Germany (approval number 048-08; 18th of March 2008) and informed consent was obtained from all patients.

Open Access This article is licensed under a Creative Commons Attribution 4.0 International License, which permits use, sharing, adaptation, distribution and reproduction in any medium or format, as long as you give appropriate credit to the original author(s) and the source, provide a link to the Creative Commons licence, and indicate if changes were made. The images or other third party material in this article are included in the article’s Creative Commons licence, unless indicated otherwise in a credit line to the material. If material is not included in the article’s Creative Commons licence and your intended use is not permitted by statutory regulation or exceeds the permitted use, you will need to obtain permission directly from the copyright holder. To view a copy of this licence, visit <http://creativecommons.org/licenses/by/4.0/>.

References

- Bilotta MT, Petillo S, Santoni A, Cippitelli M (2020) Liver X receptors: regulators of cholesterol metabolism, inflammation, autoimmunity, and cancer. *Front Immunol* 11:584303. <https://doi.org/10.3389/fimmu.2020.584303>
- Bock C et al (2014) Strong correlation between N-cadherin and CD133 in breast cancer: role of both markers in metastatic events. *J Cancer Res Clin Oncol* 140:1873–1881. <https://doi.org/10.1007/s00432-014-1750-z>
- Candelaria NR et al (2014) Antiproliferative effects and mechanisms of liver X receptor ligands in pancreatic ductal adenocarcinoma cells. *PLoS ONE* 9:e106289. <https://doi.org/10.1371/journal.pone.0106289>
- Chen L, Zhang L, Xian G, Lv Y, Lin Y, Wang Y (2017) 25-Hydroxycholesterol promotes migration and invasion of lung adenocarcinoma cells. *Biochem Biophys Res Commun* 484:857–863. <https://doi.org/10.1016/j.bbrc.2017.02.003>
- Chen T, Xu J, Fu W (2020) EGFR/FOXO3A/LXR- α Axis promotes prostate cancer proliferation and metastasis and dual-targeting LXR- α /EGFR shows synthetic lethality. *Front Oncol* 10:1688. <https://doi.org/10.3389/fonc.2020.01688>
- Courtaut F et al (2015) Liver X receptor ligand cytotoxicity in colon cancer cells and not in normal colon epithelial cells depends on LXR β subcellular localization. *Oncotarget* 6:26651–26662. <https://doi.org/10.18632/oncotarget.5791>
- Derangère V et al (2014) Liver X receptor β activation induces pyroptosis of human and murine colon cancer cells. *Cell Death Differ* 21:1914–1924. <https://doi.org/10.1038/cdd.2014.117>
- Ditsch N et al (2012) Retinoid X receptor alpha (RXR α) and peroxisome proliferator-activated receptor gamma (PPAR γ) expression in breast cancer: an immunohistochemical study. *Vivo* 26:87–92
- Doan TB, Graham JD, Clarke CL (2017) Emerging functional roles of nuclear receptors in breast cancer. *J Mol Endocrinol* 58:R169–r190. <https://doi.org/10.1530/jme-16-0082>
- Gong H et al (2007) Estrogen deprivation and inhibition of breast cancer growth in vivo through activation of the orphan nuclear receptor liver X receptor. *Mol Endocrinol* 21:1781–1790. <https://doi.org/10.1210/me.2007-0187>
- Harbeck N, Gnant M (2017) Breast cancer. *Lancet* 389:1134–1150. [https://doi.org/10.1016/s0140-6736\(16\)31891-8](https://doi.org/10.1016/s0140-6736(16)31891-8)
- Harbeck N et al (2019) Breast cancer. *Nat Rev Dis Primers* 5:66. <https://doi.org/10.1038/s41572-019-0111-2>
- Heublein S, Mayr D, Meindl A, Kircher A, Jeschke U, Ditsch N (2017) Vitamin D receptor, Retinoid X receptor and peroxisome proliferator-activated receptor γ are overexpressed in BRCA1 mutated breast cancer and predict prognosis. *J Exp Clin Cancer Res* 36:57. <https://doi.org/10.1186/s13046-017-0517-1>
- Hutchinson SA, Lianto P, Roberg-Larsen H, Battaglia S, Hughes TA, Thorne JL (2019) ER-negative breast cancer is highly responsive to cholesterol metabolite signalling. *Nutrients*. <https://doi.org/10.3390/nu11112618>
- Jalaguier S et al (2017) Complex regulation of LCoR signaling in breast cancer cells. *Oncogene* 36:4790–4801. <https://doi.org/10.1038/onc.2017.97>
- Jeschke U et al (2019) The prognostic impact of the aryl hydrocarbon receptor (AhR) in primary breast cancer depends on the lymph node status. *Int J Mol Sci*. <https://doi.org/10.3390/ijms20051016>
- Le Cornet C et al (2020) Circulating 27-hydroxycholesterol and breast cancer tissue expression of CYP27A1, CYP7B1, LXR- β , and ER β : results from the EPIC-Heidelberg cohort. *Breast Cancer Res* 22:23. <https://doi.org/10.1186/s13058-020-1253-6>
- Lin CY, Gustafsson J (2015) Targeting liver X receptors in cancer therapeutics. *Nat Rev Cancer* 15:216–224. <https://doi.org/10.1038/nrc3912>
- Long H, Guo X, Qiao S, Huang Q (2018) Tumor LXR expression is a prognostic marker for patients with hepatocellular carcinoma. *Pathol Oncol Res* 24:339–344. <https://doi.org/10.1007/s12253-017-0249-8>
- Lou R et al (2019) Liver X receptor agonist T0901317 inhibits the migration and invasion of non-small-cell lung cancer cells in vivo and in vitro. *Anticancer Drugs* 30:495–500. <https://doi.org/10.1097/cad.0000000000000758>
- McDonnell DP et al (2014) Obesity, cholesterol metabolism, and breast cancer pathogenesis. *Cancer Res* 74:4976–4982. <https://doi.org/10.1158/0008-5472.Can-14-1756>
- Melloni G et al (2018) Prognostic role of liver X receptor-alpha in resected stage II and III non-small-cell lung cancer. *Clin Respir J* 12:241–246. <https://doi.org/10.1111/crj.12522>
- Müller K et al (2019) Prognostic relevance of RIP140 and ER β expression in unifocal versus multifocal breast cancers: a preliminary report. *Int J Mol Sci*. <https://doi.org/10.3390/ijms20020418>
- Nazih H, Bard JM (2020) Cholesterol, oxysterols and LXRs in breast cancer pathophysiology. *Int J Mol Sci*. <https://doi.org/10.3390/ijms21041356>

- Nelson ER et al (2013) 27-Hydroxycholesterol links hypercholesterolemia and breast cancer pathophysiology. *Science* 342:1094–1098. <https://doi.org/10.1126/science.1241908>
- Nguyen-Vu T et al (2013) Liver X receptor ligands disrupt breast cancer cell proliferation through an E2F-mediated mechanism. *Breast Cancer Res* 15:R51. <https://doi.org/10.1186/bcr3443>
- Pan H, Zheng Y, Pan Q, Chen H, Chen F, Wu J, Di D (2019) Expression of LXR- β , ABCA1 and ABCG1 in human triple-negative breast cancer tissues. *Oncol Rep* 42:1869–1877. <https://doi.org/10.3892/or.2019.7279>
- Pommier AJ et al (2010) Liver X Receptor activation downregulates AKT survival signaling in lipid rafts and induces apoptosis of prostate cancer cells. *Oncogene* 29:2712–2723. <https://doi.org/10.1038/onc.2010.30>
- Pondé NF, Zardavas D, Piccart M (2019) Progress in adjuvant systemic therapy for breast cancer. *Nat Rev Clin Oncol* 16:27–44. <https://doi.org/10.1038/s41571-018-0089-9>
- Prüfer K, Boudreaux J (2007) Nuclear localization of liver X receptor alpha and beta is differentially regulated. *J Cell Biochem* 100:69–85. <https://doi.org/10.1002/jcb.21006>
- Repa JJ, Mangelsdorf DJ (2000) The role of orphan nuclear receptors in the regulation of cholesterol homeostasis. *Annu Rev Cell Dev Biol* 16:459–481. <https://doi.org/10.1146/annurev.cellbio.16.1.459>
- Scoles DR, Xu X, Wang H, Tran H, Taylor-Harding B, Li A, Karlan BY (2010) Liver X receptor agonist inhibits proliferation of ovarian carcinoma cells stimulated by oxidized low density lipoprotein. *Gynecol Oncol* 116:109–116. <https://doi.org/10.1016/j.ygyno.2009.09.034>
- Shao W et al (2020a) Cytoplasmic PPAR γ is a marker of poor prognosis in patients with Cox-1 negative primary breast cancers. *J Transl Med* 18:94. <https://doi.org/10.1186/s12967-020-02271-6>
- Shao W et al (2020b) Cytoplasmic and nuclear forms of thyroid hormone receptor β 1 are inversely associated with survival in primary breast cancer. *Int J Mol Sci*. <https://doi.org/10.3390/ijms21010330>
- Sixou S et al (2018) Importance of RIP140 and LCoR subcellular localization for their association with breast cancer aggressiveness and patient survival. *Transl Oncol* 11:1090–1096. <https://doi.org/10.1016/j.tranon.2018.06.006>
- Sung H, Ferlay J, Siegel RL, Laversanne M, Soerjomataram I, Jemal A, Bray F (2021) Global cancer statistics 2020: GLOBOCAN estimates of incidence and mortality worldwide for 36 cancers in 185 countries. *CA Cancer J Clin*. <https://doi.org/10.3322/caac.21660>
- Vedin LL, Lewandowski SA, Parini P, Gustafsson JA, Steffensen KR (2009) The oxysterol receptor LXR inhibits proliferation of human breast cancer cells. *Carcinogenesis* 30:575–579. <https://doi.org/10.1093/carcin/bgp029>
- Wang B, Tontonoz P (2018) Liver X receptors in lipid signalling and membrane homeostasis. *Nat Rev Endocrinol* 14:452–463. <https://doi.org/10.1038/s41574-018-0037-x>
- Wang Q et al (2019) Liver X receptor activation reduces gastric cancer cell proliferation by suppressing Wnt signalling via LXR β relocalization. *J Cell Mol Med* 23:789–797. <https://doi.org/10.1111/jcmm.13974>
- Yun SH, Park MG, Kim YM, Roh MS, Park JI (2017) Expression of chicken ovalbumin upstream promoter-transcription factor II and liver X receptor as prognostic indicators for human colorectal cancer. *Oncol Lett* 14:4011–4020. <https://doi.org/10.3892/ol.2017.6659>
- Zhang X, Hofmann S, Rack B, Harbeck N, Jeschke U, Sixou S (2017) Fluorescence analysis of vitamin D receptor status of circulating tumor cells (CTCS) in breast cancer: from cell models to metastatic patients. *Int J Mol Sci*. <https://doi.org/10.3390/ijms18061318>
- Zhong D, Lyu X, Fu X, Xie P, Liu M, He F, Huang G (2020) Upregulation of miR-124-3p by liver X receptor inhibits the growth of hepatocellular carcinoma cells via suppressing cyclin D1 and CDK6. *Technol Cancer Res Treat* 19:1533033820967473. <https://doi.org/10.1177/1533033820967473>

Publisher's Note Springer Nature remains neutral with regard to jurisdictional claims in published maps and institutional affiliations.