

When Christmas decoration goes hand in hand with bronchial aspiration . . .

Ania Carsin, Melisande Baravalle-Einaudi, Jean-Christophe Dubus

▶ To cite this version:

Ania Carsin, Melisande Baravalle-Einaudi, Jean-Christophe Dubus. When Christmas decoration goes hand in hand with bronchial aspiration Respiratory Medicine Case Reports, 2017, 22, pp.266-267. 10.1016/j.rmcr.2017.09.011 . hal-01774365

HAL Id: hal-01774365 https://hal.science/hal-01774365

Submitted on 1 Jun2018

HAL is a multi-disciplinary open access archive for the deposit and dissemination of scientific research documents, whether they are published or not. The documents may come from teaching and research institutions in France or abroad, or from public or private research centers. L'archive ouverte pluridisciplinaire **HAL**, est destinée au dépôt et à la diffusion de documents scientifiques de niveau recherche, publiés ou non, émanant des établissements d'enseignement et de recherche français ou étrangers, des laboratoires publics ou privés.



Case report

Contents lists available at ScienceDirect

Respiratory Medicine Case Reports

journal homepage: www.elsevier.com/locate/rmcr



When Christmas decoration goes hand in hand with bronchial aspiration ...



Ania Carsin, Mélisande Baravalle-Einaudi, Jean-Christophe Dubus*

Pediatric Pulmonology, University Hospital Timone-Enfants, Aix-Marseille University, Marseille, France

ARTICLE INFO

Keywords: Child Foreign body aspiration Domestic injury

ABSTRACT

We report the case of a 14-month-old girl suffering from cough and wheeze around Christmas. She was treated with anti-asthmatic drugs with no success, and 3 weeks later a chest X-ray revealed a LED bulb in the left main bronchus. This LED bulb came from a Christmas light garland decorating the Christmas tree. We discuss the different Christmas objects that can be inhaled by young children, the challenge to diagnose bronchial inhalation during this winter period, and the emergence of new foreign bodies, such as LED bulbs, with a particularly aerodynamic shape.

« Oh, when I hear the Christmas tunes, I like to look back to my childhood joys ... ». We are not absolutely sure that this young, 14month-old girl will be in the same spirit in the coming years ... Indeed, two days before Christmas she developed a cough and wheeze. There was no cyanosis nor suffocation syndrome. Her general practitioner found bilateral wheezing with no respiratory distress, and due to a past history of wheezing she was treated with inhaled salbutamol and oral prednisolone. Three weeks later her clinical status had not improved and a chest X-ray was performed. A U-shaped radiopaque foreign body was localized in the left main bronchus (Fig. 1). A light-emitting diode (LED) bulb was successfully removed by rigid bronchoscopy under general anesthesia (Fig. 2). To note, several attempts were necessary because the anode and/or cathode penetrated the bronchial mucosa during the removal procedure. The patient was symptom free after the LED removal. Finally, the parents reported a missing LED bulb on the Christmas light garland decorating the Christmas tree.

To diagnose a foreign body in the respiratory tract at the Christmas period in a young child may be a challenge. Nearly all children are sick during this period. Acute viral bronchiolitis and other winter upper and lower wheezy respiratory diseases are so frequent that a misdiagnosis may be easy, particularly when a suffocation episode is absent. For the little that there is a history of wheezing, as in our case report, an antiasthmatic treatment is wrongly prescribed. Therefore the "Christmas bronchial aspiration" should be of particular knowledge, because the imagination of our children for inhaling objects, including Christmas decorations, is limitless. For instance, inhalation of plastic Christmas bow pins have resulted in several deaths in the past, obliging the 3M Company to modify the circular base of the bow pin into the form of a cross to decrease the risk of aspiration asphyxia with an object that does not completely obstruct the airway [1]. More recently, a flat plastic

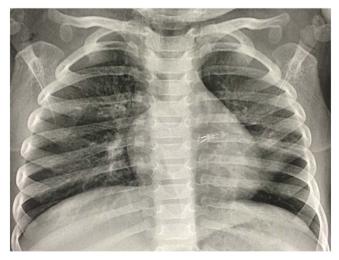

Fig. 1. Chest X-ray of a 14-month-old girl showing a U-shaped radiopaque foreign body into the left main bronchus.

Christmas tree embedded within granulomatous cords causing almost complete airway obstruction, and requiring tracheostomy before extraction, has been removed 2 years after the inhalation [2]. The occurrence of new technologies for Christmas decorations, such as LED bulbs, with an aerodynamic design facilitating the bronchial penetration despite its size, lead to new respiratory foreign bodies for whom extraction is not always easy. To our knowledge, only another Chinese case report [3] of a 15-month-old girl with a LED bulb in the right main

* Corresponding author. Pediatric Pulmonology, University Hospital Timone-Enfants, 264, rue Saint-Pierre, 13385 Marseille Cedex 5, France. *E-mail address:* jean-christophe.dubus@ap-hm.fr (J.-C. Dubus).

http://dx.doi.org/10.1016/j.rmcr.2017.09.011

Received 30 June 2017; Accepted 28 September 2017

2213-0071/ © 2017 The Authors. Published by Elsevier Ltd. This is an open access article under the CC BY-NC-ND license (http://creativecommons.org/licenses/BY-NC-ND/4.0/).

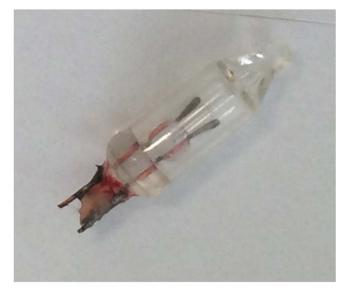

Fig. 2. The LED bulb from the Christmas light garland decorating the Christmas tree removed from the left main bronchus.

bronchus has been reported, but monitoring such cases may be of interest to possibly reconsider the shape of some LED bulbs.

Conflict of interest

None.

Acknowledgements

Thank you to Mrs Robbins for her English review of the manuscript.

References

- L.G. Siegel, H.V. Mendenhall, S.L. Liston, Christmas bow pins: a potential inhaled foreign body made safer by industrial modifications, South Med. J. 74 (1981) 17–20.
- [2] J. Philip, M. Bresnihan, N. Chambers, A Christmas tree in the larynx, Pediatr. Anaesth. 14 (2004) 1016–1020, http://dx.doi.org/10.1111/j.1460-9592.2004. 01510.
- [3] C.T. Lau, L. Lan, K. Wong, P.K. Tam, A light bulb moment: an unusual cause of foreign body aspiration in children, BMJ Case Rep. (2015), http://dx.doi.org/10. 1136/bcr-2015-211452 bcr 2015211452.